



अ० भा० आ० सं० अस्पताल / A.I.I.M.S. HOSPITAL
बाह्य रोगी विभाग / Out Patient Department
अस्पताल के अन्दर धूमपान मना है। / SMOKING IS PROHIBITED IN HOSPITAL PREMISES



बाह्य शल्यचिकित्सा

UHID:108373977



Dept No: 20250220003398

प्रियेश कुमार / PRIYESH KUMAR

S/O SUNIL KUMAR

7Y 5M 9D / M(पुरुष)

RANI PAKARI BETTIAHY WEST
CHAMPARAN, BIHAR, Pin 0, INDIA
Ph: 7257834383 General Rs. 0
New Patient

कमरा / Room

G-31

Queue /
संख्या

N20

Unit-I, Paediatric Surgery
OPD.



Reporting: 08:42:10
09/06/2025

ब० र० वि० पंजीकृत सं० / O.P.D. Regn. No.

आयु
Age

पता / Address

निदान / Diagnosis

Pain Abdomen

दिनांक / Date

उपचार / Treatment

2

CT: Perigastric & Retroperitoneal
Lymphadenopathy
Largest 7cm

<https://childhelpinghand.org/>

Appointment on.....
for.....
Dept./Clinic.....

Ref to Ped Medicine for
work up - Dr. Aditya
Ped Oncology



Pradhan Mantri Jan Arogya Yojana
PM-JAY
प्रधानमंत्री जन आरोग्य योजना
(pmjay.gov.in)

CLEAN AND GREEN AIIMS / एम्स का यही संकल्प, स्वच्छता से काया कल्प

अंगदान-जीवन का बहुमूल्य उपहार / ORGAN DONATION - A GIFT OF LIFE

O.R.B.O., AIIMS, 26588360, 26593444, www.orbo.org Helpline - 1060 (24 hrs service)



मेरा अस्पताल
My Hospital
meraaspatal.nhp.gov.in

बाल राल्यचिकित्सा
UHD:108373977
Dept No: 20260220003396
पिपेश कुमार / PRIYESH KUMAR
S/O SUNIL KUMAR
FY 7A1 18D - M (पुलक)
RANI PAKARI BETTIANY WEST
CHAMPARAN, BIHAR, Pin. D, INDIA
Ph: 7257934383 General Rs. 0
Follow Up Patient

कमरा / Room
G-31
Queue / संख्या
F31
Unit: Paediatric Surgery
OPD.



HR NB - mets LN / Bone / Bone
- 40 Pain abdomen
↓
Gnd: - poorly differentiated
HR NB

USA: 11/6/25 - 8x6cm hypo echogenic
solid mass (L) para-aortic region

CECT abd + chest - (L) AP mass,
(21/6) (L) HDUN, nodal
mets (+), Bone (+)

PEECT - (19/6) - lobulated AP
mass → (L) suprarenal.
(L) para-aortic / aortic canal
retrocard LN.
H-penic - Bm mets (+)

↓
Staged in chemo (L) P. onco.

Rapid WJEC #1 = 28/6/25
#5 = 16/8/25

- no fresh mxx post chemo

- sent for st.

Adv: -- ~~to~~ R/w: P. onco for followup (today - 18/8/25).

1. To get CECT abdomen & PET CT to
assess IRDA + mets status

chemo continue donation - AIDS blood bank.
2 - 10pRBC

3 - R/w above reports to assess for
resectability on Mar 9Ams. Surpamit
SRB



अ० भा० आ० सं० अस्पताल / A.I.I.M.S. HOSPITAL

बहिरंग रोगी विभाग / Out Patient Department



अस्पताल के अन्दर धूम्रपान मना है। / SMOKING IS PROHIBITED IN HOSPITAL PREMISES

बाल चिकित्सा विभाग



UHID: 108373977
ABHA: 91-7842-2230-8529
singhpriyesh302017@abdm
Dept No: 20250030015416

कमरा / Room

C-209

Queue /
संख्या

N9

Unit-III, Paediatric

OPR-6

रोगी पंजीकृत सं० / O.P.D. Regn. No.

प्रियेश कुमार / PRIYESH KUMAR

S/O SUNIL KUMAR
TY 5M 11D / M(पुरुष)

RANI PAKARI BETTIAHY WEST
CHAMPARAN, BIHAR, Pin: 0, INDIA
Ph: 7257934383 General Rs. 0
New Patient

बुध, शनि, Wed, Sat (बुध, शनि)



Reporting: 08:19:22
11/06/2025

आयु
Age

पता / Address

निदान / Diagnosis

? NHL

दिनांक / Date

उपचार / Treatment

5
26.6

→ 90 abdominal pain x 2 months,

dull aching, intermittent

aggravation, over whole abdomen, no sleep disturbance

low x 2 months,

high grade, disoriented 10-12%.

<https://childhelpinghand.org/> medication, but no weight gain
apathetic & rigors

• no white ⊕ & used apathetic

• no progressive pallor

• no intermittent vomiting

* No peric swelling

10 days back,

resolved in 5 days

→ no h/o loose stools / constipation / bleeding from any site /

headache / cough / cold / difficulty breathing,

→ no h/o blastomycosis

→ no h/o TB / malignancy in family

family h/o



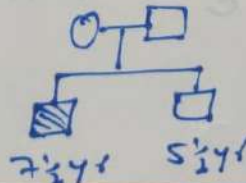

प्रधानमंत्री जन आरोग्य योजना
(pmjay.gov.in)

CLEAN AND GREEN AIIMS / एम्स का यही संकल्प, स्वच्छता से काया कल्प
अंगदान - जीवन का बहुमूल्य उपहार / ORGAN DONATION - A GIFT OF LIFE
O.R.B.O., AIIMS, 26588360, 26593444, www.orbo.org Helpline - 1060 (24 hrs service)



meraaspatal.nhp.gov.in

birth h/o
development h/o 7th

immunisation h/o → did not receive sy immunisation

* h/o dog bite OM 15/05/25, Category II

on regimen

0.3, 2 giv
D₂₀ 0 waited
(12/6/25)

Imp: ? NHL
? soft tissue tumor

O/E

P ⊕ I - C - C - C - E

PIA: soft, 35 ⊕
m HSM

* admitted in INBC

09/6 to 10/6

→ firm, mass palpable at epigastrium
Δ upper periumbilical region
ill defined, immobile, not moving w
resp. mild tenderness ⊕

<https://childhelpinghand.org/>

Uc: 9.2 7900
N₅₅ 641

MCV: 75

MCH: 23.4

RBC: 16.3



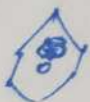

Mtx: reg

LFT RFT / any lab / U/L: ⊕

U/H: clear

AUS: 55 ⊕, 1 ⊕

CT Abdomen - enlarged perigastric L.N.
measuring 68x55mm,

lesions showed focus calcifications on

MU on 12/6/25

c 2pm

21/6

PSC clinic

→ well defined heterogenous soft tissue density
- 66x69 mm in left paracardiac &
postcardiac region

? NHL

old I/W by Aditya Sir

→ refer to casualty

LFT/RFT/LON

: 7 months / for transfusion

USG WIA

: send for screening for
HIV and hepatitis

OBG
PSC GRIM

→ R. S. W. S. M.

विकिरण नैदानिक विभाग

अ० भा० आ० सं०, नई दिल्ली-११००२६

DEPARTMENT OF RADIODIAGNOSIS

A.I.I.M.S., NEW DELHI - 110029

PLAIN X-RAY/CONTRAST STUDIES REQUISITION FORM

Name : Priyanka

Age/Sex : 7y/M

Ref. Deptt./Unit :

Date : 11/05/23

Indoor (Bed No.) / Outdoor / Casualty

UHID No. :

LMP :

108373977

Examination Required :

Clinical History and Examination :

SICLO NHL

clo Abdominal pain

O/E - 5x5cm mass palpable in
epigastrium & L Hypochondrium

Clinical / Working Diagnosis :

<https://childhelpinghand.org/>

Blood Urea / S. Creatinine :

Any h / o allergy or asthma :

(for IVU patients only) :

Signature of Referring Physician / Date :

Consent :

I hereby give consent for the performance of any diagnostic or therapeutic radiological procedure with or without the use of contrast injection and / or sedation. The associated complications and risks have been explained to me.

Signature of Patient / Date :

Your appointment is on : _____

Room No. : _____

Time Slot : 8:30 9:00 9:30 10:00 10:30 11:00 11:30 12:00 12:30

X-Ray No. :

Size / No. of Films

Date :

Kvp/mAS:

Sign. of Radiographer :

P.T.O.

11-06-2025

W/A

USG Abdomen

- Liver: (N) size and echotexture. No focal lesion. IHBD.
- Gall Bladder: (N). No calculus
- CBD/PV: Not dilated
- Pancreas: visualized Head appears normal in bulk and echogenicity. Rest (obscured)
- Spleen: (N) size. No focal lesion.
- Rt Kidney: (N) size and echotexture. and maintained. No calculus.
- Lt Kidney: Mild hydronephrosis (N) size and echotexture. and maintained. No calculus.
- Urinary Bladder: Distended.
- Free Fluid: Absent

Report :

→ A (8x6)cm heterogeneously hypoechoic solid mass lesion is located in (C) para-aortic region, extending up to renal hilum. The

<https://childhelpinghand.org/>

lesions shows few hyperechoic areas? calcifications
vasculature couldn't be commented upon due to technical limitation

? causing (C) mild hydronephrosis.

Dr. M. M.

Sign. of Radiologist / Date : .

विकिरण नैदानिक विभाग
अ०भा०आ०सं०, नई दिल्ली-110029
DEPARTMENT OF RADIODIAGNOSIS
A.I.I.M.S., NEW DELHI - 110029

Case discussed
in RC
↓
to do CECT
chest +
abdomen

ULTRASOUND/COMPUTER TOMOGRAPHY REQUISITION FORM

Name: बाल चिकित्सा विभाग
UHID: 108373977
Dept No: 20250030015416
प्रियेश कुमार / PRIYESH KUMAR
S/O SUNIL KUMAR
7Y 5M 12D / M/(पुरुष)
RANI PAKARI BETTIAHY WEST
CHAMPARAN, BIHAR, Pin.O. INDIA
Ph: 7257934383 General Rs. 0
New Patient

कमरा / Room
C-217
Queue /
संख्या N2
Unit-I, PCSC PAEDS.

/ Unit :

Date: 12 / 6 / 2025

UHID No. :

LMP :

Exam

Ultrasound

CT

HRCT

Dual Phase CT

Interventional Procedure

CT Angiography

Clinical History and Examination :

do abdominal pain x 1 month.

do fever x 1 month

<https://childhelpinghand.org/>

Clinical / Working Diagnosis :

Any Previous Studies (Please provide No. if available):
Blood Urea / Serum Creatinine (for CT patients only):
Any h/o allergy or asthma :

RC discussion → Scan quality poor
(by outside) in degenerated RP
soft tissue tumor
midline RP mass c large
vessels being
encased

Signature of Referring Physician / Date :

Consent :

I hereby given consent for the performance of any diagnostic or therapeutic radiological procedure with or without the use of contrast injection and / or sedation. The associated complications and risks have been explained to me.

advised to repeat CECT chest + abdomen

CECT chest + abdomen

Signature of Patient / Date :

US / CT Number :

Signature of Radiographer / Date :

Dr. Shreshtha Kaushik
Senior Resident
DM, Pediatric Oncology
Department of Pediatrics
AIIMS, New Delhi-110029

No. of Films used :

18/8/2



अ० भा० आ० सं० अस्पताल / A.I.I.M.S. HOSPITAL
बहिरंग रोगी विभाग / Out Patient Department

अस्पताल के अन्दर धूम्रपान मना है। / SMOKING IS PROHIBITED IN HOSPITAL PREMISES



शरीर

एक
विम

बाल चिकित्सा विभाग
UHID: 108373977



Dept No: 20250030015416

प्रियेश कुमार / PRIYESH KUMAR

S/O SUNIL KUMAR
7Y 5M 12D / M (पुरुष)
RANI PAKARI BETTIAHY WEST
CHAMPARAN, BIHAR, Pin: 0, INDIA
Ph: 7257934383 General Rs. 0
New Patient

कमरा / Room
C-217

Queue /
संख्या N2
Unit-I, PCSC PAEDS.

OPR-6

रोगी सं. पंजीकृत सं. / O.P.D. Regn. No.

आयु
Age

पता / Address

गुरु



Reporting: 01:40:03
12/06/2025

निदान / Diagnosis

दिनांक / Date

उपचार / Treatment

Detailed H/o in Previous OPD (and

Re discussion

scan quality → Poor
ill defined RP soft tissue tumor
large vessels being
succeeded.

Plan

Rpt CECT chest + abd.
USG abd → screening → USA guided Bx
diff → 21/6/25
act manner.

Adv

- to do

CBC
KFT/LFT
PT/APTT/INR
HIV
viral markers
AFP/LDH/BHCG
Mtx → (205) sweat
lab

- Take date for CECT
chest + abdomen

11/6/25

KFT/LFT → (W)

7050
10-1 2600 4.54 leuc

USG abd → 8x6 cm

heterogeneous hypoechoic
solid mass lesion located in
para aortic and pre-aortic region.
extending upto the renal hilum.

lesion show calcification
causing mild HbN



CLEAN AND GREEN AIIMS / एम्स का यही संकल्प, स्वच्छता से काया कल्प
अंगदान-जीवन का बहुमूल्य उपहार / ORGAN DONATION - A GIFT OF LIFE
O.R.B.O., AIIMS, 26588360, 26593444, www.orbo.org Helpline - 1060 (24 hrs service)





अ. भा. आ. सं. अस्पताल / A.I.I.M.S. HOSPITAL
बहिरंग रोगी विभाग / Out Patient Department



उ. डा. चिकित्सा विभाग
UHID: 108373977

कमरा / Room
C-209 ISES

Queue / संख्या
F16
Unit-III, Paediatric.

OPR-6



Dept No: 20250030015416

प्रियेश कुमार / PRIYESH KUMAR

1. No.

एकक / Unit
विभाग / Dept

नाम / Name

S/O SUNIL KUMAR
7Y 5M 14D / M(पुरुष)
RANI PAKARI BETTIAHY WEST
CHAMPARAN, BIHAR, Pin-0, INDIA
Ph: 7257934383 General Rs. 0
Follow Up Patient

बुध, शनि, Wed, Sat (बुध, शनि)

पता / Address



Reporting: 08:28:52
14/06/2025

निदान / Diagnosis

Retropertitoneal mass under evaluation.

दिनांक / Date

उपचार / Treatment

25-6

* Intermittent abdominal pain(+).

No % vomiting / abdominal distension / anuria

% → <https://childhelpinghand.org/>

Nepalier.

%A → Nontender.

diffuse mass

(+) Umbilical

region.

(Pulse - not apparent)

LB140625200 108373977



LH14062501321 108373977



LC1406251910 108373977



Mr PRIYESH KUMAR

Adv

→ CBC, LFT, RFT, LDH.

→ PT-INR, aPTT

→ AFP, β HCG.

Smart Lab



प्रधानमंत्री जन आरोग्य योजना
(pmjay.gov.in)

CLEAN AND GREEN AIIMS / एम्स का यही संकल्प, स्वच्छता से काया कल्प
अंगदान - जीवन का बहुमूल्य उपहार / ORGAN DONATION - A GIFT OF LIFE
O.R.B.O., AIIMS, 26588360, 26593444, www.orbo.org Helpline - 1060 (24 hrs service)



meraaspatal.nhp.gov.in

- Dangelym explained
- Urine routine examination.
- Ultrasound abdomen
- ECG abdomen + chest (Request for expedite ✓)
- Bopsy date — 21/06/25 (Request for expedite ✓)
- PET-CT form given
- Review with reports to MCB Daycare tomorrow
- N/V → OPD (POC) @ 2pm · 16/06/25

<https://childhelpinghand.org/>


Dr. Shukla
SR

Room: 60/61
Dr. Shri / Dr. Supriya

विकिरण नैदानिक
अभ्यास, न
DEPARTMENT OF
A.I.I.M.S., NEW

बाल चिकित्सा विभाग
UHID: 108373977
Dept No: 20250030015416
प्रियेश कुमार / PRIYESH KUMAR
S/O SUNIL KUMAR
7Y 5M 14D / M (पुरुष)
RANI PAKARI BETTIAHY WEST
CHAMPARAN, BIHAR, Pin-0, INDIA
Ph: 7257934383 General Rs. 0
Follow Up Patient

कमरा / Room
C-209
Queue / संख्या
F16
Unit-III, Paediatric.

बुध, शनि, Wed, Sat (बुध, शनि)

Reporting: 08:28:52
14/08/2025

ULTRASOUND/COMPUTED TOMOGRAPHY REQUISITION FORM

Name : Age / Sex : Ref. Deptt. / Unit : Date :

Indoor (Bed No.) / Outdoor / Casualty OPD No. / UHID No. : LMP :

Examination Required :

Ultrasound Doppler (Arterial / Venous) Interventional Procedure
CT abdomen HRCT Dual Phase CT CT Angiography

Clinical History and Examination :

Abdominal pain / x 1 month.
Fever

<https://childhelpinghand.org/>

Clinical / Working Diagnosis :

US abdomen (Referred med muel).

Any Previous Studies (Please provide No. if available) :
Blood Urea / Serum Creatinine (for CT patients only) :
Any h/o allergy or asthma :

Referred NB/RMS/40.
? Lymphoma

Signature of Referring Physician / Date :

Kimly anidee US abdomen

Consent :

I hereby given consent for the performance of any diagnostic or therapeutic radiological procedure with or without the use of contrast injection and / or sedation. The associated complications and risks have been explained to me.

Signature of Patient / Date :

Kimly anidee

US / CT Number :

No. of Films used :

Signature of Radiographer / Date :

Department of Nuclear Medicine and PET
All India Institute of Medical Sciences, New Delhi, India.



¹⁸F-FDG WHOLE BODY PET-CT STUDY

Patient Name: PRIYESH KUMAR		Age/Sex: 7Y/M
Study ID: FDG/34870/25	UHID: 108373977	Date: 19.06.2025
Indication: C/o retroperitoneal mass under evaluation, ?rhabdomyosarcoma ?neuroblastoma. FDG PET/CT for baseline evaluation.		

Procedure: PET-CT acquisition was done 60 minutes after injection of 7 mCi ¹⁸F-FDG by intravenous route, from the level of vertex to mid-thigh. CT was done for attenuation correction and anatomical localization.

PET-CT Findings:

Head and Neck: FDG avid left supraclavicular lymph node noted 1.3 x 1.1 cm. Increased tracer uptake noted in bilateral palatine tonsils with few sub-centimetric bilateral cervical lymph nodes – infective.

Thorax: FDG avid enlarged lymph node noted in left paratracheal/paraesophageal lymph node, measuring 1.9 x 1.7 cm. Few sub-centimetric bilateral axillary lymph nodes noted with preserved fatty hilum. Few paratracheal, prevascular, AP window, subcarinal and bilateral hilar lymph nodes noted, some of them showing calcifications, with no significant tracer uptake – likely infective. Physiological FDG uptake is seen in the myocardium.

<https://childhelpinghand.org/>

Abdomen-Pelvis: FDG avid irregular multi-lobulated retroperitoneal mass measuring 7.7x8.4x13.1(APxTRxCC) cm with internal necrosis and coarse calcification, abutting posterior wall of stomach antero-medially, spleen postero-laterally, closely abutting the left kidney posteriorly and encasing vessels & ureter in renal hilum causing left hydroureteronephrosis. Mass is also noted encasing abdominal aorta, splenic artery. Left adrenal not separately visualized. Few FDG avid aortocaval, paraaortic, and gastro-hepatic lymph nodes, largest measuring 1.6 x 1.6 cm in gastrohepatic region. Few sub-centimetric bilateral inguinal lymph nodes noted with preserved fatty hilum. Normal FDG distribution is noted in the liver, spleen, kidneys, gastrointestinal tract and urinary bladder. No ascites is noted.

Musculo-Skeletal System: FDG avid marrow based lesion noted in bilateral humerus, scapulae, multiple vertebrae, sacrum, multiple pelvic bones and bilateral femora. Physiological FDG distribution is seen in the visualized axial and appendicular skeleton.

IMPRESSION:

Metabolically active retroperitoneal mass with extension as described above – likely primary (neuroblastoma) with left supraclavicular, left paratracheal/paraesophageal & retroperitoneal lymph nodes and marrow lesions – metastatic. Adv: HP/MIBG correlation.

Dr Arup Roy
Senior Resident

Prof. C S Bal
Consultant



अ० भा० आ० सं० अस्पताल / A.I.I.M.S. HOSPITAL बहिरंग रोगी विभाग / Out Patient Department



अस्पताल के अन्दर धूम्रपान मना है। / SMOKING IS PROHIBITED IN HOSPITAL PREMISES

बाल चिकित्सा विभाग

UHID: 108373977

कमरा / Room
C-217

Queue /
संख्या
F24
Unit-I, PCSC PAEDS,

OPR-6

एकक / Unit

विभाग / Dept.

Dept No: 20250030018018

प्रियेश कुमार / PRIYESH KUMAR

Regn. No.

नाम / Name

पता / Address

S/O SUNIL KUMAR
7Y 5M 19D / M(पुरुष)

RANI PAKARI BETTIAHY WEST
CHAMPARAN, BIHAR, Pin: 0, INDIA
Ph: 7257934383 General Rs. 0
Follow Up Patient



Reporting: 02:51:37
19/06/2025

निदान / Diagnosis

Retroperitoneal mass & evaluation

दिनांक / Date

उपचार / Treatment

Tumor marker → Negative
LDH = 572.

CBC / LFT / RFT → 15/6/25 → no TB.

Biopsy (18/6/25) → oncopath
PET scan (19/6/25) → PET discim
CERT Abd + Chest (21/6/25).

O/E HD stable

PIA - no ↑ distension

Tenderness (+)

Biopsy during (+)

LC2106251902 108373977

LH21062501325 108373977



Mr. PRIYESH KUMAR...

Plan

①

CERT Chest + Abdomen → 21/06/25 (same day)

②

CBC / LFT / RFT / LDH. ~~day~~ (21/06/25).

③

N/V 23/06/25 at 2pm POC & reports



Pradhan Mantri Jan Arogya Yojana
Ayushman Bharat
PM-JAY
उपचारों और आरोग्य योजना
(pmjay.gov.in)

CLEAN AND GREEN AIIMS / एम्स का यही संकल्प, स्वच्छता से काया कल्प

अंगदान-जीवन का बहुमूल्य उपहार / ORGAN DONATION - A GIFT OF LIFE

O.R.B.O., AIIMS, 26588360, 26593444, www.orbo.org Helpline - 1060 (24 hrs service)

Shamini
CA PO
मेरा
अस्पताल
My Hospital
meraaspatal.nhp.gov.in



अखिल भारतीय आयुर्विज्ञान संस्थान, नई दिल्ली
ALL INDIA INSTITUTE OF MEDICAL SCIENCES, NEW DELHI
DEPARTMENT OF PATHOLOGY

Patient Name	: PRIYESH KUMAR	UHID NO.	: 108373977
Accession No	: S2531783	F/H Name	: S/O SUNIL KUMAR
Age/Sex	: 7Y /Male	Additional ID	: NA
Clinic/Dept	: Paediatrics	Unit	: N/A
Consultant Incharge	: Dr. Rachna Seth	Request Date/Time	: 19-06-2025 /00:00:00
		Receiving Date/Time	: 19-06-2025 /12:27:49

HISTOPATHOLOGY REPORT

GROSS EXAMINATION:

Accession No. : S2531783A

Specimen labelled as "retroperitoneal mass biopsy " comprises of multiple linear soft cores measuring 0.2-1 cm.

MICROSCOPIC EXAMINATION:

Sections examined show a small round cell tumor with large areas of necrosis and scant neuropil. features of poorly differentiated neuroblastoma. Schwannian stroma, ganglion cells and nucleoli are absent.

Mitotic-Karyorrhectic Index (MKI) is high (greater than 4%).

The tumor cells are immunopositive for PHOX2B and synaptophysin while are negative for SALL4 and LCA.

Diagnosis: Poorly differentiated neuroblastoma

<https://childhelpinghand.org/>

DIAGNOSIS:

S2531783A Retroperitoneal mass Biopsy from retroperitoneal mass • Neuroblastoma, NOS 9500/3

End Report

Reporting Resident: Dr. Sunil Kumar Mallick

Reporting Faculty: Dr. Lavleen Singh, M.D.
Assistant Professor

Reporting Date/Time: 23-06-2025 11:48

Disclaimer :

1. This report is electronically generated and does not require a signature or stamp to be considered valid.
2. The pathology diagnosis is to be interpreted by the treating physician in conjunction with clinical features, imaging, and other investigations.



अखिल भारतीय आयुर्विज्ञान संस्थान, नई दिल्ली
All India Institute Of Medical Sciences, New Delhi

UHID: 108373977 Sex : Male
Patient Name : Mr PRIYESH KUMAR Sample Received Date : 21-Jun-2025 18:46 PM
Age : 7Y 5m Department : Paediatrics
Lab Name : Dept of Laboratory Medicine Lab Sub Centre : Smart Lab New OPD Block
Reg Date : 21-Jun-2025 15:59 PM Sample Collection Date : 21-Jun-2025 13:12 PM
Recommended By : Lab Reference No : 2515975104
Sample Details : LC2106251902 Sample Type : Serum

Report

BIOCHEMISTRY

Test Name (Methodology)	Result	UOM	Reference
Urea (Urease/GLDH)	15	mg/dL	17 - 49
Creatinine (Jaffe compensated)	0.4	mg/dL	0.4-0.6
Uric Acid (Uricase Colorimetric)	2.3	mg/dL	3.4 - 7.0
Calcium (G-Nitro-5'-methyl-BAPfA)	9.4	mg/dL	8.8 - 10.8
Phosphate (Phosphomolybdate Reduction)	5.7	mg/dL	2.5-4.5
Sodium (ISE (indirect))	139	mmol/L	135 - 145
Potassium (ISE (indirect))	4.0	mmol/L	3.5-5.1
Chloride (ISE (indirect))	97	mmol/L	98-107
Bilirubin (T) (Colorimetric diazo)	0.11	mg/dL	0 - 1
Bilirubin (D) (Diazo Gen.2 Jendrassik-Grof)	0.06	mg/dL	0 - 0.2
Bilirubin (I) (Calculated)	0.05	mg/dL	0 - 0.9
ALT (IFCC without pyridoxal phosphate)	10	U/L	0 - 26
AST (IFCC without pyridoxal phosphate)	27	U/L	<=40
ALP (PNPP/AMP Buffer-IFCC)	153	U/L	142 - 335
Total protein (Biauret Method)	8.1	g/dL	6.0 - 8.0
Albumin (Bromocresol Green/BCG)	3.8	g/dL	3.8 - 5.4
Globulin (Calculated)	4.3	g/dL	3.0 - 3.7
A/G ratio (Calculated)	0.9		0.8-2.0
LDH (L to P-IFCC Reference)	513	U/L	120 - 300

-----End of Report-----

Dr. Sudip Kumar Datta
(MD Biochemistry)

Dr. Tushar Sehgal
(DM Hematopathology)

Dr. Suneeta Meena
(MD Microbiology)

Dr Pratibha Tulip
22-Jun-2025 02:09

Attention: Please collect blood samples by puncturing the rubber cap of the vacutainers. Manual opening of caps and filling it must be avoided strictly. Lab reports are subjected to pre-analytical errors due to inappropriate patient preparation, phlebotomy practices, storage and transport. Please inform SMART Lab in case of any discrepancies with the expected results on the same day on Ext.no. 2526



NABL Accredited Testing Laboratory
DEPARTMENT OF MICROBIOLOGY
 National HIV Reference Laboratory, Room No-2062/2103
 2nd Floor, Teaching Block, Ph: 011-26594340/3198
 AIIMS, New Delhi- 110029



Certificate No. MC-2472

HIV TEST REPORT FORM

Name and address of ICTC center: AIIMS (form to be filled in duplicate)

NAME: Surname Kumar Middle Name — First Name Priyesh

Gender: M/F/TG Age: 7 years PID: GCSAICTCDLSOU0012 15378 Lab ID 25/15378

Date and time blood drawn: 24/06/25 (DD/MM/YY) 4:20 (HH:MM)

Test Details:

Specimen type: Serum / Plasma / Whole Blood Specimen Quality: Good / Compromised / Outside Collection

Date and time specimen tested: 25/06/25 (DD/MM/YY) 02:10 - 05:20 (HH:MM)

Note:

- Column 2 and 3 to be filled only when HIV 1 & 2 antibody discriminatory test(s) used
- No cell has to be left blank; indicate as NA where not applicable.

Column 1	Column 2	Column 3	Column 4
Name of HIV test Kit	Reactive/Nonreactive (R/NR) for HIV-1 antibodies	Reactive/Nonreactive (R/NR) for HIV-2 antibodies	Reactive/Nonreactive (R/NR) for HIV antibodies
COMB AIDS	<u>—</u>	<u>—</u>	NON REACTIVE
Test II:	<u>—</u>	<u>—</u>	<u>—</u>
Test III:	<u>—</u>	<u>—</u>	<u>—</u>

Interpretation of the result: Tick(✓) relevant

- ☒ Specimen is Negative for HIV antibodies
 - Specimen is Positive for HIV-1 antibodies
 - *Specimen is Positive for HIV antibodies (HIV 1 and HIV 2; or HIV 2 alone)
 - Specimen is Indeterminate for HIV antibodies. Collect the fresh sample in two-four weeks.

*Confirmation of HIV 2 sero-status at identified referral laboratory through ART centers.

Name & Signature
 Laboratory Technician

End of report

Name & Signature
 Laboratory In-charge



अ० भा० आ० सं० अस्पताल / A.I.I.M.S. HC
बहिरंग रोगी विभाग / Out Patient Department
अस्पताल के अन्दर धूम्रपान मना है। / SMOKING IS PROHIBITED IN HOSPITAL



बाल चिकित्सा विभाग
UHD: 108373977



Deft No: 20250030018018

प्रियेश कुमार / PRIYESH KUMAR

S/O SUNIL KUMAR
TY SM 23D / MR (पुं) 59)
RAN: PAKARI BETTAHY WEST
CHAMPARAN, BIHAR, Pin 0, INDIA
Ph: 7257934383 General Rs. 0
Follow Up Patient

कमरा / Room
C-210

Queue /
संख्या F17

Unit: POC,

सोम



Reporting: 01:36:09
23/06/2025

OPR-6

ब० र० वि० पंजीकृत सं० / O.P.D. Regn. No.

आयु
Age

पता / Address

25/06/25
24/06/25

निदान / Diagnosis

Poorly Diff. Neuroblastoma

दिनांक / Date

उपचार / Treatment

25-11 R

Biopsy - Poorly Diff NB.

MKI - High > 4%.

<https://childhelpinghand.org/> Synaptophysin - +ve

PET discussion - 24/06/25

RC discussion for IDRF - 26/06/25.

S.LDH - 572

Adv.

9.7 > 10.86 / 5.43
4.43 (L)

LF1/KF1 - (N)

B/L BMA + BMB.
[Dated on 27/06/25
at 8am.]

HIV (ICTC) -
Gate No. 1.

HBsAg / anti HCV

S. Ferritin → B1



CLEAN AND GREEN AIIMS / एम्स का यही संकल्प, स्वच्छता से काया कल्प
अंगदान-जीवन का बहुमूल्य उपहार / ORGAN DONATION - A GIFT OF LIFE
O.R.B.O., AIIMS, 26588360, 26593444, www.orbo.org Helpline - 1060 (24 hrs service)





अ० भा० आ० सं० अस्पताल / A.I.I.M.S. HOSPITAL बहिरंग रोगी विभाग / Out Patient Department



शरीरमाद्यं खलु धर्मसाधनम्

बाल चिकित्सा विभाग

UHID:108373977

कमरा / Room

C-209

Queue /
संख्या

F12

Unit-III, Paediatric.

C.K. 108245
OPR-6

एकक / Unit

विभाग / Dept.

नाम /

प्रियेश कुमार / PRIYESH KUMAR

सं०/O.P.D. Regn. No.

S/O SUNIL KUMAR
7Y 5M 28D / M(पुरुष)

RANI PAKARI BETTIAHY WEST
CHAMPARAN, BIHAR Pin-0 INDIA
Ph: 7257934383
Follow Up Patient

बुध, शनि, Wed, Sat (बुध, शनि)



Reporting: 09:11:14
28/06/2025

पता / Address

निदान / Diagnosis

दिनांक / Date

उपचार / Treatment

40 Poorly differentiated NB

workup

Re discussion

① RP mass, renal vessels encased

② HDN mild

Nodal metastasis

Bones → (N)

PET CT

→ debilitated mass RP

① suprarenal mass

② Para aortic LN, aortic canal LN, revascular

③ Supraduodenal LN

Ble Pelvic Bone marrow mets.

④ HDN

vertebral + sacrum + pelvic involvement

HIV

viral markers] NP

Ble BMA + BMbx

→ done on 27/6/2025.

LDH

→ 513, Si. femur → 170

CLEAN AND GREEN AIIMS / एम्स का यही संकल्प, स्वच्छता से काया कल्प

अंगदान-जीवन का बहुमूल्य उपहार / ORGAN DONATION - A GIFT OF LIFE

O.R.B.O., AIIMS, 26588360, 26593444, www.orbo.org Helpline - 1060 (24 hrs service)



meraaspatil.nhp.gov.in



सरीरमाद्यं खलु धर्मसाधनम्

एकक/Unit

विभाग/Dept.

नाम/Name

अ० भा० आ० सं० अस्पताल / A.I.I.M.S. HOSPITAL बहिरंग रोगी विभाग / Out Patient Department

अरु

बाल चिकित्सा विभाग

UHID: 108373977



Dept No: 20250030016016

प्रियेश कुमार / PRIYESH KUMAR

कमरा / Room

C-209

Queue /
संख्या

F21

Unit-III, Paediatric,

EMISES

OPR-6

Regn. No.

पता/Address

S/O SUNIL KUMAR

7Y 6M 2D / M/(पुरुष)

RANI PAKARI BETTIAHY WEST

CHAMPARAN, BIHAR, Pin: D, INDIA

Ph: 7257934383

General Rs. 0

Follow Up Patient

बुध, शनि, Wed, Sat (बुध, शनि)



Reporting: 09:07:18

02/07/2025

निदान/Diagnosis

Metastatic NB / Hodgkin's Lymphoma - Cycle 1

दिनांक/Date

उपचार/Treatment

14

25-15

Abent
9.2.2025

Rapik Cojec

(08/06/2025 - 29/06/2025)

Tawpain x 2 days.

Not passed stool.

<https://childhelpinghand.org/>

% → Afebrile.

Chest-clear, NVR.

% → Off nontender

Abdomen - not palpable

Adv/ - Antihist - G-CSF.

Tab. Paracetamol 500mg 3/4 tab QID.

Tab. Brufen 400mg 1/2 tab BD. x 3 days.

Syr. Dactulose 10ml 1DS x 3 days



Pradhan Mantri Jan Arogya Yojana
PM-JAY
प्रधानमंत्री जन आरोग्य योजना
(pmjay.gov.in)

CLEAN AND GREEN AIIMS / एम्स का यही संकल्प, स्वच्छता से काया कल्प

अंगदान-जीवन का बहुमूल्य उपहार / ORGAN DONATION - A GIFT OF LIFE

O.R.B.O., AIIMS, 26588360, 26593444, www.orbo.org Helpline - 1060 (24 hrs service)



My Hospital
meraaspatal.nhp.gov.in



शरीरपादं खलु धर्मसाधनम्

एकक/Unit _____

विभाग/Dept. _____

नाम/Name _____

अ० भा० आ० सं० अस्पताल / A.I.I.M.S. HOSPITAL बहिरंग रोगी विभाग / Out Patient Department

अस्पताल के अन्दर भ्रमण करने वाले के लिए / For Patients

बाल चिकित्सा विभाग

UHID: 108373977



Dept No: 20250030018018

प्रियेश कुमार / PRIYESH KUMAR

S/O SUNIL KUMAR
7Y 6M 5D / M (पुरुष)

RANI PAKARI BETTIAHY WEST
CHAMPARAN, BIHAR, Pin: 0, INDIA
Ph: 7257934383 General Rs. 0
Follow Up Patient

कमरा / Room

C-209

Queue /
संख्या

F18

Unit-III, Paediatric.

PREMISES

OPR-6

LC0707252376

108373977

LH07072501695

108373977

Tr PRIYESHKUMAR

बुध, शनि, Wed, Sat (बुध, शनि)



Reporting: 08:47:58
05/07/2025

निदान/Diagnosis

Metastatic NB / High risk. — last chemo cycle 1

दिनांक/Date

उपचार/Treatment

15-12

(08/6/25).

o Jawpain — Resolved.

o Constipation — Empiric.

<https://childhelpinghand.org/>

GCSF ongoing.

Blood investigations
— NA.

Cycle 2 due on 07/07/25.

14/7/25
(205)
Mtx test.

Reading on
14/7/25
10Am

Abx

Date for chemo

To be added
to weekly list.

CBC, LFT, RFT

0mm

(Check blood investigations prior to chemo)



Pradhan Mantri Jan Arogya Yojana
PM-JAY
आरोग्य जन आरोग्य योजना
(pmjay.gov.in)

CLEAN AND GREEN AIIMS / एम्स का यही संकल्प, स्वच्छता से काया कल्प
अंगदान-जीवन का बहुमूल्य उपहार / ORGAN DONATION - A GIFT OF LIFE
O.R.B.O., AIIMS, 26588360, 26593444, www.orbo.org Helpline - 1060 (24 hrs service)



मेरा अस्पताल
My Hospital
meraaspatal.nhp.gov.in



अ० भा० आ० सं० अस्पताल / A.I.I.M.S. HOSPITAL
बहिरंग रोगी विभाग / Out Patient Department



अस्पताल के अन्दर धूम्रपान मना है। / SMOKING IS PROHIBITED IN HOSPITAL PREMISES

शरीरपादं खलु धर्मसाधनम्

एकक / Unit

विभाग / Dept.

नाम / Name

बाल चिकित्सा विभाग



UHID: 108373977

ABHA: 91-7842-2230-8529

singhpriyesh302017@abdm

Dept No: 20250030015416

कमरा / Room

C-209

Queue /
संख्या

F17

Unit-III, Paediatric,

OPR-6

Regn. No.

पता / Address

प्रियेश कुमार / PRIYESH KUMAR

S/O SUNIL KUMAR
7Y 6M 12D / M/(पुरुष)

RANI PAKARI BETTAHY WEST
CHAMPARAN, BIHAR, Pin-0, INDIA
Ph: 7257934383 General Rs. 0
Follow Up Patient

बुध, रानि, Wed, Sat (बुध, रानि)



Reporting: 08:35:55
12/07/2025

निदान / Diagnosis

Metastatic NB - nn

दिनांक / Date

उपचार / Treatment

Post Cycle 1 - 28/6 - 29/6

due for Cycle 2 - GCST till - 6/7.

<https://childhelpinghand.org/> - avery cdms

No new complaints

Adv Feeds being accepted.

- Sister Tiny - for cdms.

also accepted.

- POC file on 14/07/25.

N/- 16/07/25

8.5 > $\frac{5420}{990} (90 \times 10^3)$

Dr. DM Resident
Paediatric Oncology
DMC - 52671
AIIMS - New Delhi



CLEAN AND GREEN AIIMS / एम्स का यही संकल्प, स्वच्छता से काया कल्प

अंगदान-जीवन का बहुमूल्य उपहार / ORGAN DONATION - A GIFT OF LIFE

O.R.B.O., AIIMS, 26588360, 26593444, www.orbo.org Helpline - 1060 (24 hrs service)



My Hospital
meraapatal.nhp.gov.in



DISCHARGE SUMMARY
ALL INDIA INSTITUTE OF MEDICAL SCIENCES, New Delhi
Division of Oncology
Department of Pediatrics
Phone no: Peds casualty: 011-26594225

Name: Priyesh Kumar	Age/ Sex: 7 yrs / male	Bed No: NPW/2013
UHID: 108373977	Date of admission: 14 /07/25	Date of discharge: 16 /07/25
Consultant: Prof Rachna Seth/Dr. Kana Ram Jat/ Dr. JP Meena/ Dr. Aditya Gupta		
Diagnosis: • HR Neuroblastoma for cycle 2 chemotherapy		
Address: Champaran Bihar		
Mobile No: 7257934387		

Child is a known case of HR Neuroblastoma came for cycle 2 chemotherapy

History of presenting illness:

Child is a known case of HR Neuroblastoma for cycle 2 chemotherapy.

He had no complaints at the time of admission.

No history of fever, cough, coryza, difficulty breathing, oxygen requirement

No history of abdominal pain, diarrhea, vomiting

No history of loss of consciousness, seizures, headache

No history of burning micturition or increased frequency of micturition

No history of blood in stools, urine

No h/o joint pain or skin rash

Past history:

Onset of symptoms since 3 months, when child started developing pain abdomen and fever for which he was evaluated.

Mass biopsy-Poorly differentiated NB, MXI- high, PHOX2B, synaptophysin +, Poorly differentiated NB

USG Abdomen - 8x6cm heterogenous, hypoechoic solid mass lesion.

CECT Chest and abdomen- Left retroperitoneal mass, renal vein involvement, Left HDUN

PET CT- Lobulated mass RP, Left suprarenal mass, Left paraaortic LN, aortocaval, retrocaval, left

infraclavicular. Bilateral pelvic bone marrow mass, left HDN, vertebral, sacrum with pelvis involvement, suggestive of HR Neuroblastoma with metastasis to bone, bone marrow, lymph nodes.

Birth History

Full term/ NVD/ Cry at birth, no history of adverse perinatal events/ feeling well. Birth weight- 2.5 kg

Developmental history

Appropriate for age.

Immunization history: Immunised as per age

Family history: No history of malignancy in family.

EXAMINATION AT ADMISSION:

Child is alert, awake, oriented to time, place and person lying on bed.

Vitals:

Pulse: 98/ minute

RR: 22/ minute

SpO2: 100%

B/P – 98/64 mmHg

Afebrile to touch

Anthropometry:

Parameter	Value	Z score
Weight		
Height	124	0.43 Z
BSA	0.95	

<https://childhelpinghand.org/>

General examination:

No pallor

No icterus, cyanosis, clubbing, lymphadenopathy, edema.

No oral ulcers.

No signs of vitamin deficiency.

No rash/eschar noted.

Systemic examination:

Respiratory examination :

Auscultation: Normal vesicular breath sounds, no added sounds..

CVS Examination:

Auscultation: S1S2 normal, no murmurs

Per abdomen examination:

Inspection: abdomen is non-distended, umbilicus is central and inverted, no dilated veins

Palpation: no tenderness, rigidity,

No HSM

Percussion: Tympanic note on percussion, no e/o of any free fluids.

Auscultation: Bowel sounds present

Neurological examination.

HMF intact. Cranial Nerve Normal, power tone normal, DTR Normal. No focal deficits.

WARD COURSE:

Child is a known case of HR Neuroblastoma admitted for cycle 2 chemotherapy.

Treatment given:

Chemotherapy as per protocol

INVESTIGATIONS:

<https://childhelpinghand.org/>

Hematology:

Date	Hb (gm/ dl)	TLC (/ mm3)	ANC	Platelets (lacs/ mm3)
7/7/25	8.5	5420	990	90k

Biochemistry:

Date	Urea/ Cr	Na/ K	TB/ DB	AST/ ALT	Ca/ Po4	TP/ Alb	uric acid
07/7/25	18/0.3	140/3.8	0.2/0.1	28/16	9.1/4.2	7.6/ 3.8	2.7

EXAMINATION AT DISCHARGE:

Child is alert, awake, oriented to time, place and person lying on bed.

Vitals:

Pulse: 94/ minute

RR: 21/ minute

SpO2: 100% at room air

1059

OTp issuer



अ० भा० आ० सं० अस्पताल / A.I.I.M.S. HOSPITAL
ब्रिजिंग रोमी विभाग / Out Patient Department



Unit-III: Paediatric,
Queue / संख्या
F18
Dept No: 20250030015416

कमरा / Room
G-208
Unit-III: Paediatric,
Queue / संख्या
F18

PROHIBITED IN HOSPITAL PREMISES

OPR-6

S/O SUNIL KUMAR
7Y 6M 19D / M/पुरुष
RANI PAKARI BETTAHY WEST
CHAMPARAN BHAR Pin: 0 IN/IA
Ph: 7257934383 General Rs. 0
Follow Up Patient

डिप. नं. Web Ser (डिप. नं.)



ब०रो०यि० पंजीकृत सं०/O.P.D. Regn. No.

आयु
Age

पता/Address

निदान/Diagnosis

दिनांक/Date

उपचार/Treatment

26-7/25
2

N/v 21/07/25

CBC/LFT/URT.

<https://childhelpinghand.org/>

Summary for H/A

Dr. Amitabh
DM Resident
Pediatric Oncology
DMC - 52671
AIIMS - New Delhi



N → 23/07/25
w/vr (Bt report) -

DM Resident
Pediatric Oncology
AIIMS, New Delhi



CLEAN AND GREEN AIIMS / एम्स का यही संकल्प, स्वच्छता से काया कल्प
अंगदान-जीवन का बहुमूल्य उपहार / ORGAN DONATION - A GIFT OF LIFE
O.R.B.O., AIIMS, 26588360, 26593444, www.orbo.org Helpline - 1060 (24 hrs service)





अ० भा० आ० सं० अस्पताल/A.I.I.M.S. HC
बहिरंग रोगी विभाग /Out Patient Depa
अस्पताल के अन्दर धूमपान मना है।/SMOKING IS PROHIBITED IN HOSPIT

LC2208252795 108373977
LA2208250203 108373977



Mr PRIYESHK

बाल चिकित्सा विभाग
UHID:108373977



Dept No: 20250030015416
Clinic No: 2025/POC/237

प्रियेश कुमार / PRIYESH KUMAR

S/O SUNIL KUMAR
7Y 7M 4D / M(पुरुष)
RANI PAKARI BETTIAHY WEST
CHAMPARAN, BIHAR, Pin-0, INDIA
Ph: 7257934383 General Rs. 0
Follow Up Patient

कमरा / Room
C-210
Queue / संख्या
F45
Unit-I, POC



Reporting: 02:01:29
04/08/2025

ब० र० वि० पंजीकृत सं०/O.P.D. Regn. No.

आयु
Age

पता/Address

237/25

निदान/Diagnosis

D HR-NB

उपचार/Treatment

दिनांक/Date

23

Adv

o ABC, LCR, KCR

o Next visit 11/08/25

<https://childhelpinghand.org/>

का.



बाल चिकित्सा विभाग
UHID:108373977



Dept No: 20250030015416
Clinic No: 2025/POC/237

प्रियेश कुमार / PRIYESH KUMAR

S/O SUNIL KUMAR
7Y 7M 11D / M(पुरुष)
RANI PAKARI BETTIAHY WEST
CHAMPARAN, BIHAR, Pin-0, INDIA
Ph: 7257934383 General Rs. 0
Follow Up Patient

कमरा / Room
C-210
Queue / संख्या
F31
Unit-I, POC



Reporting: 01:50:04
11/08/2025

Flu E CBC, LFT/RFT ON
23/8/25

Rel
MD

28-7-25



CLEAN AND GREEN AIIMS / एम्स का यही संकल्प, स्वच्छता से काया कल्प
अंगदान-जीवन का बहुमूल्य उपहार/ORGAN DONATION - A GIFT OF LIFE
O.R.B.O., AIIMS, 26588360, 26593444, www.orbo.org Helpline - 1060 (24 hrs service)



बाल चिकित्सा विभाग
UHID: 108373977



Dept No: 20250030015418

प्रियेश कुमार / PRIYESH KUMAR

कमरा / Room

C-209

Queue /
संख्या

F23

Unit-III, Paediatric.

N/V 23/8/25
CBC/PT/MT

S/O SUNIL KUMAR
TY 8M 3D / M (पुरुष)

RANI PAKARI BETTIAHY WEST
CHAMPARAN, BIHAR, Pin-0, INDIA

Ph: 7257934383 General Rs. 0

Follow Up Patient

बुध, शनि, Wed, Sat (बुध, शनि)



Reporting: 09:30:41
03/09/2025

Shri
DR. G. SHRAVANI REDDY
Senior Resident
Paediatric Oncology
Dept. of Paediatrics
All India Institute of Medical Sciences
New Delhi- 110029

12 27.15
% Redness (R) eye admt.

No % trauma/discharge.

% → Redness ⊕ (R) eye.

<https://childhelpinghand.org/>

~~Adv~~ →

Adv / — Ophthalmology review (RPE casualty).

→ N/V → OPD (R) → 05/09/25

@ 2pm

Dr. Shikhar Kumar (M)



अ० भा० आ० सं० अस्पताल / A.I.I.M.S. HOSPITAL
 बहिर्भागी विभाग / Out Patient Department
 अस्पताल के अंदर धूम्रपान मना है। / SMOKING IS PROHIBITED IN HOSPITAL PREMISES



रोगी का नाम / Patient Name
 S/O SUNIL KUMAR
 7Y 7M 25D / M (पुरुष)
 RANI PAKARI BETTIAHY WEST
 CHAMPARAN BIHAR Pin: 0. INDIA
 Ph: 7257934383 General Rs. 0
 Follow Up Patient

कमरा / Room
 G-31
 Queue / संख्या
F33
 Unit-I, Paediatric Surgery
 OPD.



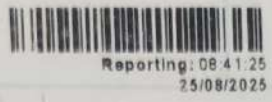

वॉरंटोविंग पंजीकृत सं० / O.P.D. Regn. No. **OPR-6**

आयु / Age	पता / Address
-----------	---------------

रोग / Diagnosis

flu/yo HR-MB

दिनांक / Date

उपचार / Treatment

(Pt J Rashora)

PET CT dated 26/9/25

CT CT Aba + chest date not taken.

76 29.7.25

5 years of rapid weight loss
<https://childhelpinghand.org/>
 Hep + chemo started for 1 day.

Appointment on.....
 Dept./Clinic.....

child has no from complaints
 abdominal distension ↑

Rashora

no lo SOB

Resistant will be done
 test 8th chemo.
 & still 1.5 month left
 & request to grade 4
 for Sx after 1.5-2 month

pain abdomen

passing stool
 normally.

Abh 11/9/25 → To discuss w/

1) 11/9/25 → To discuss w/

date of surgery



CLEAN AND GREEN AIIMS / एम्स का यही संकल्प, स्वच्छता से काया कल्प
 अंगदान-जीवन का बहुमूल्य उपहार / ORGAN DONATION - A GIFT OF LIFE
 O.R.B.O., AIIMS, 26588360, 26593444, www.orbo.org Helpline - 1060 (24 hrs service)



बाल शल्यचिकित्सा
UHID:108373977
Dept No: 20250220003396
प्रियेश कुमार / PRIYESH KUMAR

कमरा / Room
G-31
Queue /
संख्या
F68
Unit-I, Paediatric Surgery
OPD

S/O SUNIL KUMAR
7Y 8M 1D / M(पुरुष)
RANI PAKARI BETTIAHY WEST
CHAMPARAN, BIHAR, Pin-0, INDIA
Ph: 7257934383 General Rs. 0
Follow Up Patient



Reporting: 08:43:03
01/09/2025

Flucllo HR NB

met: LW / Bone / Bone
name

→ #6 COJEC on 28/8/25

→ CECT abd - 29/9/25 dated

PET CT = 26/9/25

Appointment on 3/9/25
for
Dept/Clinic

Dr: Parly diff
NB
→ blood donated
Cld/w Dr. P. Goel :-

Ref to Dr. Anshu 03/9/25
GAN

<https://childhelpinghand.org/>

- Referred from P. Goel for dx
- But chemo not yet completed - IDRF status/
- met status post chemo = NOT KNOWN
- we don't know if child will be operable/
- resectable after chemo.

Sonam
SR PS



अ० भा० आ० सं० अस्पताल/A.I.I.
बहिरंग रोगी विभाग /Out Patient
अस्पताल के अन्दर धूमपान मना है।/SMOKING IS PROHIB.



बाल चिकित्सा विभाग
UHID: 108373977

कमरा / Room
C-210
Queue / संख्या
F24
Unit-I, POC.

ब० र० वि० पंजीकृत सं० / O.P.D. Regn. No.

Dept No: 20250030016416
Clinic No: 2025/POG/237

प्रियेश कुमार / PRIYESH KUMAR

S/O SUNIL KUMAR
7Y 8M 8D / M/(पुरुष)
RANI PAKARI BETTIAHY WEST
CHAMPARAN, BIHAR, Pin: 0, INDIA
Ph: 7257934383 General Rs. 0
Follow Up Patient



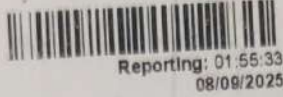

आयु
Age

पता / Address

237/25

निदान/Diagnosis

दिनांक/Date

उपचार/Treatment

30-7-25

N/V

→ OPD

15/09/25

POC @ 2pm

with CBC, LFT, RFT

<https://childhelpinghand.org/>

Dr. RUKSANA SIDHIQUE P.R.
DM Resident
Pediatric Oncology
AIIMS, New Delhi

Betadine gargle ~ OPD
Tab DEXAMETHASONE (4mg) ① BD
✓ ② ③

Tab. EMASET (4mg) ① sub TDS
✓ ② ③

x 4 days

Dr. Rukana Sidhique P.R.
DM Resident
Pediatric Oncology
AIIMS, New Delhi



CLEAN AND GREEN AIIMS / एम्स का स्वच्छता अभियान

अंगदान-जीवन का बहुमूल्य उपहार/ORGAN DONATION - A GIFT OF LIFE

O.R.B.O., AIIMS, 26588360, 26593444, www.orbo.org Helpline - 1060 (24 hrs service)





अ० भा० आ० सं० अस्पताल/A.I.I.M.S. HOSPITAL



बात चिकित्सा विभाग,
UHID:108373977
Dept No: 20250030015416

कमरा / Room
C-207
Queue / संख्या
F25
Unit-III, Paediatric.

Department
HOSPITAL PREMISES

OPR-6

एकक/Unit
विभाग/Dept.

प्रियेश कुमार / PRIYESH KUMAR

S/O SUNIL KUMAR
7Y 8M 20D / M(पुरुष)
RANI PAKARI BETTIAHY WEST
CHAMPARAN, BIHAR, Pin:0, INDIA
Ph: 7257934383 General Rs. 0
Follow Up Patient

रुध, रानि, Wed, Sat (रुध, रानि)

त सं०/O.P.D. Regn. No.



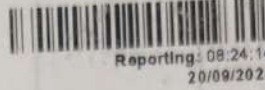

Reporting: 08:24:14
20/09/2025

पता/Address

निदान/Diagnosis

दिनांक/Date

उपचार/Treatment

31.12.24

30.12.24

N/P

24/10/25 त CBE/LFT/NAAT DPD

Shravan

<https://childhelpinghand.org/>

DR. G. SHRAVANI REDDY
Senior Resident
Paediatric Oncology
Dept. of Paediatric
All India Institute of Medical Sciences
New Delhi-110029

① Symp Osetamivir
(1mg/12mg) 2.5 ml BD

② Symp To Septicemia DS - ①
all anti day - 1 month

③ Betadine gargles - 300 ml
Shravan

DR. G. SHRAVANI REDDY
Senior Resident
Paediatric Oncology
Dept. of Paediatric
All India Institute of Medical Sciences
New Delhi-110029

शरीरमाद्यं खलु धर्मसाधनम्



CLEAN AND GREEN AIIMS / एम्स का यही संकल्प, स्वच्छता से काया कल्प

अंगदान-जीवन का बहुमूल्य उपहार/ORGAN DONATION - A GIFT OF LIFE

O.R.B.O., AIIMS, 26588360, 26593444, www.orbo.org Helpline - 1060 (24 hrs service)



My Hospital
meraaspatil.nhp.gov.in

	 प्रयोगशाला चिकित्सा विभाग Department of Laboratory Medicine अखिल भारतीय आयुर्विज्ञान संस्थान, नई दिल्ली All India Institute of Medical Sciences, New Delhi		 

UHID:	108373977	Sex :	Male
Patient Name :	Mr PRIYESH KUMAR	Sample Received Date :	30-Sep-2025 10:43 AM
Age :	7Y 9m	Department :	Paediatrics
Reg Date :	29-Sep-2025 18:15 PM	Sample Collection Date:	29-Sep-2025 15:37 PM
Recommended By :		Sample Details :	LC2909252950
Lab Sub Centre:	SMART Lab, New RAK OPD	Lab Reference No:	2516536800

Report

BIOCHEMISTRY

Test Name (Methodology)	Result	UOM	Bio. Ref. Interval
Sample Type : Serum			
Urea (Urease/GLDH)	21	mg/dL	17 - 49
Creatinine (Jaffe compensated)	0.4	mg/dL	0.4-0.6
Uric Acid (Uricase Colorimetric)	2.5	mg/dL	3.4 - 7.0
Calcium (5-Nitro-5-methyl-BAPTA)	9.3	mg/dL	8.8 - 10.8
Phosphate (Phosphomolybdate Reduction)	3.6	mg/dL	2.5-4.5
Sodium (ISE (indirect))	137	mmol/L	135 - 145
Potassium (ISE (indirect))	4.3	mmol/L	3.5-5.1
Chloride (ISE (indirect))	106	mmol/L	98-107
Bilirubin (T) (Colorimetric diazo)	0.07	mg/dL	0 - 1
Bilirubin (D) (Diazo Gdn. 2 Jendrassik-Grof)	0.07	mg/dL	0 - 0.2
Bilirubin (I) (Calculated)	0.14	mg/dL	0 - 0.9
ALT (IFCC without pyridoxal phosphate)	12	U/L	0 - 26
AST (IFCC without pyridoxal phosphate)	18	U/L	<=40
ALP (PNPP, AMP Buffer - IFCC)	210	U/L	142 - 335
Total protein (Biuret Method)	7.5	g/dL	6.0 - 8.0
Albumin (Bromocresol Green (BCG))	4.4	g/dL	3.8 - 5.4
Globulin (Calculated)	3.1	g/dL	3.0 - 3.7
A/G ratio (Calculated)	1.4		0.8-2.0

<https://childhelpinghand.org/>

-----End of Report-----

Dr. Sudip Kumar Datta
(MD Biochemistry)

Dr. Tushar Sehgal
(DM Hematopathology)

Dr. Suneeta Meena
(MD Microbiology)

Dr. Sudip Kumar Datta MD
(Biochemistry)
30-Sep-2025 11:01

UHID:	108373977	Sex :	Male
Patient Name :	Mr PRIYESH KUMAR	Sample Received Date :	08-Oct-2025 15:20 PM
Age :	7Y 9m	Department :	PAED-SURGERY
Reg Date :	08-Oct-2025 15:20 PM	Sample Collection Date:	08-Oct-2025 13:03 PM
Recommended By :		Sample Details :	LH08102501628
Lab Sub Centre:	SMART Lab, New RAK OPD	Lab Reference No:	2516584142

Report

HEMATOLOGY

Test Name (Methodology)	Result	UOM	Bio. Ref. Interval
Sample Type : EDTA Whole Blood			
Hb (SLS-photometry)	9.60	g/dL	11.5 - 15.5
Hematocrit (Direct Measure)	32.30	%	35 - 45
RBC count (Impedance)	3.30	10 ⁶ /μL	4.0 - 5.2
WBC count (Fluo. flow cytometry)	3.92	10 ³ /μl	5.0 - 13.0
Platelet count (Impedance)	138.00	10 ³ /μL	170 - 450
MCV (Calculated)	97.90	fL	77 - 95
MCH (Calculated)			25 - 33
MCHC (Calculated)	29.70	g/dL	31 - 37
RDW-CV (Calculated)	23.80	%	11.6 - 14
Neutro (Fluo. flow cytometry)	37.00	%	23-53%
Lympho (Fluo. flow cytometry)	35.20	%	23-53%
Eosino (Fluo. flow cytometry)	0.80	%	1-4%
Mono (Fluo. flow cytometry)	26.50	%	2-10%
Baso (Fluo. flow cytometry)	0.50	%	0-1%
NRBC	0	%	
Neutro - Abs (Calculated)	1.45	10 ³ /μl	2.0-8.0
Lympho- Abs (Calculated)	1.38	10 ³ /μl	1.0-5.0
Eosino - Abs (Calculated)	0.03	10 ³ /μl	0.1 - 1.0
Mono - Abs (Calculated)	1.04	10 ³ /μl	0.2 - 1.0
Baso - Abs (Calculated)	0.02	10 ³ /μl	0.02 - 0.1

-----End of Report-----

Dr. Sudip Kumar Datta
(MD Biochemistry)

Dr. Tushar Sehgal
(DM Hematopathology)

Dr. Suneeta Meena
(MD Microbiology)

Dr Tushar Sehgal DM
(Hematopathology)
08-Oct-2025 19:04



अ० भा० आ० सं० अस्पताल / A.I.I.M.S. HOSPITAL बहिरंग रोगी विभाग / Out Patient Department



अस्पताल के अन्दर धूम्रपान मना है। / SMOKING IS PROHIBITED IN HOSPITAL PREMISES

OPR-6

शरीरमाद्यं

एक/ल

विभाग/ल

बाल चिकित्सा विभाग
UHID:108373977



Dept No: 20250030015416

प्रियेश कुमार / PRIYESH KUMAR

S/O SUNIL KUMAR
7Y 9M 18D / M(पुरुष)
RANI PAKARI BETTAHY WEST
CHAMPARAN, BIHAR, Pin-0, INDIA
Ph: 7257934383 General Rs. 0
Follow Up Patient

कमरा / Room
C-207

Queue / संख्या

F32

Unit-III, Paediatric,

बुध,बनि, Wed, Sat(बुध,बनि)



Reporting: 08:20:40
18/10/2025

वि० पंजीकृत सं० / O.P.D. Rean. No

आयु
Age

LC2110252020

108373977

LH21102501414

108373977



Mr-PRIYESHKUMAR

निदान/Diagnosis

दिनांक/Date

उपचार/Treatment

31.14
9

MV on 23/10/25

CBC / LFT / RFT

<https://childhelpinghand.org/>

23/10/25

BMA + Bx Reports
23/10/25

Dr. SHAKHA VARSHNEY
Senior Resident
Dept. of Paediatrics
AIIMS, New Delhi

शरीरमाद्यं खलु धर्मसाधनम्



एम्स का यही संकल्प, स्वच्छता से काया कल्प / CLEAN AND GREEN AIIMS

अंगदान-जीवन का बहुमूल्य उपहार / ORGAN DONATION - A GIFT OF LIFE

O.R.B.O., AIIMS, 26588360, 26593444, www.orbo.org Helpline - 1060 (24 hrs service)



My Hospital
meraaspatal.nhp.gov.in

1 Poorly differentiated

आ० आ० सं० अस्पताल / A.I.I.M.S. HOSPITAL
बहिरंग रोगी विभाग / Out Patient Department
अस्पताल के अन्दर धूमपान मना है। / SMOKING IS PROHIBITED IN HOSPITAL PREMISES



OPR-6

उपचारिका / UHID: 108373877
Dept No: 20250220003396
पियेश कुमार / PRIYESH KUMAR
S/O SUNIL KUMAR
7Y 6M 22D / M (पुरुष)
RANI PAKARI BETTIARY WEST
CHAMPARAN, BIHAR, PINO, INDIA
Ph: 7257934383 General Rs. 0
Follow Up Patient

कमरा / Room G-31
Queue / संख्या F39
Unit-I, Paediatric Surgery OPD



रोगी No. पंजीकृत सं० / O.P.D. Regn. No.

आयु
Age

पता / Address



निदान / Diagnosis

दिनांक / Date

c/o High risk neuroblastoma (poorly differentiated)
उपचार / Treatment with metastasis to lymph node, bone & bone marrow

Appointment on
for
Deptt./Clinic

31.95 kg

S/p 8 cycles COJEC chemotherapy

<https://childhelpinghand.org/>

BMA (9/10/25) :- cellular bone marrow preparation shows hematopoietic cells of all series (M:E - 2:1)

• no evidence of metastasis on smears examined

CECT (6/10/25) :- • Heterogeneous, solid retroperitoneal mass in left ant. pararenal space w/ calcifications within and lobulated margins

• 1^o mass with IDRF seen - encasement of renal pedicle by mass

• >50% decrease in size of primary mass s/o partial despond, however IDRF in form of encasement of renal pedicle still seen

FDG [14/10/25] :- • metabolically active, left suprarenal mass & left supraclavicular, left paratracheal & abdominal LN

as compared to 19/6/25, interval decrease in size & metabolically activity of primary, left cervical, left supraclavicular & abdominal LN

CLEAN AND GREEN AIIMS / एम्स का यही सकल, स्वच्छता से किया कदम

अंगदान-जीवन का बहुमूल्य उपहार / ORGAN DONATION - A GIFT OF LIFE

O.R.B.O., AIIMS, 26588360, 26593444, www.orbo.org Helpline - 1060 (24 hrs service)



प्रधानमंत्री जन आरोग्य योजना
PM-JAY
आरोग्य का अधिकार
(प्रत्येक घर में)

meraaspatal.nhp.gov.in



बाल शाल्यचिकित्सा

कमरा / Room

OPR-6



UHID: 108373977
 ABHA: 0

G-31
 Unit-I

Dept No.: 20250220003396

Paediatric Surgery OPD

रोगी पंजीकृत सं० / O.P.D. Regn. No.

प्रियेश कुमार
 PRIYESH KUMAR
 S/OSUNIL KUMAR

TY BM 28D / M (पुरुष)
 Add: RANJ PAKARI BETTIAHY WEST CHAMPARAN,
 BIHAR, Pin: 0, INDIA
 Mob: 7257934383 Follow Up Patient General 0

मंगल

आयु
 Age

पता / Address

28/10/2025

Queue: F30



Reporting: 08:24:44

निदान / Diagnosis

HR (L) suprarenal vB

दिनांक / Date

उपचार / Treatment

DINMC - 28/10/25 -

(1) FDG - 19/10/25 -

31.5% 10° retroperitoneal node.
 suprarenal node
 along aorta
 crossing midline
 7180° aorta

Appointment on 30/10/25
 for
 Deptt./Clinic

(2) FDG - 14/10/25 :-

- most of metastatic site - (almost resolution of mets) disappeared
- pelvic mass region - resolved
- activity in 10 site only
- good partial response
- 7180° aorta - aorta
- suprarenal node resolved but still (1).

(3) CECT C/A - 11/11/25 - 110



CLEAN AND GREEN AIIMS / एम्स का यही संकल्प, स्वच्छता से काया कल्प
 अंगदान-जीवन का बहुमूल्य उपहार / ORGAN DONATION - A GIFT OF LIFE
 O.R.B.O., AIIMS, 26588360, 26593444, www.orbo.org Helpline - 1060 (24 hrs service)



• significant reduction in size

DRF ①

renal vessel movement ①

aorta abnormally ① ~ 130°C not fully moved,

④ CT - ④/6/2 - large multiloculated mass in (L)
suprenal region
movement of aorta, RV, IVC, spine
med HON on (L) side

Plan : BMT → rescue
Register in IRCH.

Adv : - cdllw Dr. Gali Singh

• Mo 30/01/20 @ 2pm Room 6
IRCH OPD ① Dr. S. Aravamudan

Aravamudan
CR PS



भारत सरकार
Government of India



बाल आधार

Issue Date : 05/05/2022



प्रियेश कुमार सिंह

Priyesh Kumar Singh

जन्म तिथि / DOB : 31/12/2017

पुरुष / Male

<https://childhelpinghand.org/>

यह आधार 5 वर्ष की उम्र तक ही वैध है

8022 4943 [REDACTED]

मेरा आधार, मेरी पहचान



भारतीय विशिष्ट पहचान प्राधिकरण

Unique Identification Authority of India

Print Date : 09/05/2022

पता: द्वारा: सुनील कुमार, रानी पकड़ी, वॉर्ड
न-05, बेत्तियाह, पश्चिमी चम्पारण, बिहार,
845438

<https://childhelpinghand.org/>

Address: C/O: Sunil Kumar, rani pakari,
ward no-05, Bettiah, West Champaran,
Bihar, 845438



8022 4943 [REDACTED]



1947



help@uidai.gov.in



www.uidai.gov.in



भारत सरकार
GOVERNMENT OF INDIA



सुनील कुमार

Sunil Kumar

जन्म तिथि/DOB: 06/02/1994

<https://childhelpinghand.org/>

पुरुष/ MALE

9682 1304 [REDACTED]



मेरा आधार , मेरी पहचान



सत्यमेव जयते

पता:

आत्मज: प्रेम किशोर कुशवाहा, पश्चिम टोला, वार्ड न.05, ग्राम-
रानी पकड़ी, पिपरा पकरी, पश्चिमी चम्पारण,
बिहार - 845438

Address :

<https://childhelpinghand.org/>

S/O: Prem Kishor Kushwaha, pashchim tola,
ward no.05, gram-rani pakari, Pipra Pakri,
West Champaran,
Bihar - 845438



1947



help@uidai.gov.in



www.uidai.gov.in

मेरा आधार, मेरी पहचान



भारत सरकार

Government of India



Issue Date: 26/06/2015



किरण कुमारी

Kiran Kumari

जन्म तिथि / DOB: 30/11/2000

महिला / Female <https://childhelpinghand.org/>

7119 5518 [REDACTED]

मेरा आधार, मेरी पहचान



भारतीय विशिष्ट पहचान प्राधिकरण

Unique Identification Authority of India

Print Date: 26/04/2022

पता: द्वारा: सुनील कुमार, रानी पकड़ी, वॉर्ड न-05, पिपरा
पकरी, पश्चिमी चम्पारण, बिहार, 845438

<https://childhelpinghand.org/>

Address: C/O: Sunil Kumar, rani pakdi, ward
no-05, Pipra Pakri, West Champaran, Bihar,
845438



7119 5518 [REDACTED]



1947



help@uidai.gov.in



www.uidai.gov.in



Unique ID: DL/2019/0240433

No.: 543

CHILD
HELPING
HAND

<https://childhelpinghand.org/>

Complex,
110092

Branch
Near , By Pass Road
Bulandshahr

Email
do
pinghand.org
pinghand.org

Web
pinghand.org

Contact
- 40452803